

101 Dates Drive Ithaca, New York 14850 (607) 274-4011

Progress Note

Patient: BLAYK,BONZE ANNE ROSE DOB/Age: 05/01/1956 62 Admission Date: 09/19/18 Account Number: A00088518428 Medical Record#: M000597460

Provider: Frederick R Caballes MD

<u>Subjective</u> Date of Service: 09/21/18 Interval History:

Pt seen and examined. Meds and labs reviewed. Pt continues to refuse medications and laboratory draws. Afebrile O/N

CC: Intermittent left sided CP due to known 9th left rib fx

ROS: Denied HA/dizziness, F/C, N/V, SOB, increased cough, sputum production, abd pain, diarrhea, constipation, dysuria, myalgias, arthralgias, throat pain, and new skin lesions. The rest of the 14 point ROS are unremarkable.

PHYSICAL EXAM: GEN APPEARANCE: Awake, not in acute distress HEENT: NC/AT, PERRLA, moist oral mucosa, (-) throat erythema NECK: Soft, supple, (-) cervical LAD, (-)JVD HEART: S1S2 WNL, RRR, No MRG CHEST: CTA, BL, GAE, No W/R/R, tender left lateral chest wall ABD: Soft, ND/NT, NABS 4x Q EXT: No C/C/E SKIN: Warm to touch PSYCH: No active psychosis, hallucinations, depression, SI/HI

<u>Objective</u> Active Medications:

Acetaminophen (Tylenol Tab*) 975 mg PO BID SCH Haloperidol Lactate (Haldol Inj Iv/Im*) 5 mg IV SLOW PU Q2H PRN PRN Reason: AGITATION/ANXIETY/INSOMNIA Last Admin: 09/19/18 23:51 Dose: 5 mg Hydralazine HCl (Apresoline Iv*) 10 mg IV SLOW PU Q6H PRN

PRN Reason: BLOOD PRESSURE Hydromorphone HCl (Dilaudid Inj1s*) 0.5 mg IV SLOW PU Q6H PRN PRN Reason: PAIN Last Admin: 09/19/18 12:14 Dose: 0.5 mg Levofloxacin (Levaquin Tab*) 500 mg PO Q24H SCH Last Admin: 09/21/18 11:10 Dose: Not Given Lorazepam (Ativan Inj*) 2 mg IV PUSH Q4H PRN PRN Reason: AGITATION Olanzapine (Zyprexa *Odt*) 10 mg PO DAILY SCH Last Admin: 09/21/18 09:25 Dose: Not Given Oxycodone/Acetaminophen (Percocet 5/325 Tab*) 1 tab PO Q6H PRN PRN Reason: PAIN

09/21/18
08:0009/21/18
08:00Temperature98.9 FPulse Rate911Respiratory18Rate002 Sat by Pulse95Oximetry18

Vital Signs - 8 hr

Oxygen Devices in Use Now: None

Result Diagrams:

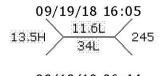



Assess/Plan/Problems-Billing

Assessment:

- Patient Problems

(1) Unspecified senile psychotic condition Current Visit: Yes Status: Acute Code(s): F03.90 - UNSPECIFIED DEMENTIA WITHOUT BEHAVIORAL DISTURBANCE SNOMED Code(s): 231438001

Comment:

-Continue Olanzapine PO daily and PRN Haldol ordered and will defer with further adjustments of antipychotics with Dr. Ehmke and BSU team

(2) Fever

Current Visit: Yes Status: Acute Code(s): R50.9 - FEVER, UNSPECIFIED SNOMED Code(s): 386661006

Comment:

-Low grade

-Afebrile O/N

-Spoke with Dr. Ehmke; left a message in voicemail earlier that pt was mildly febrile early on in hospitalization, likely due to mild tramatic rhabdomyolysis and multiple bruises sustained from physical altercation with police

-CXR and U/A not suggestive of PNA and UTI

-Refuses empiric Levaquin ordered for 5 days (ordered given pt refuses any further lab W/U and/or draws), but given above and pt being afebrile O/N, will defer -Will continue to observe

(3) Leukocytosis

Current Visit: Yes Status: Acute Code(s): D72.829 - ELEVATED WHITE BLOOD CELL COUNT, UNSPECIFIED SNOMED Code(s): 111583006

Comment:

-Please see above discussion

(4) Nasal bone fracture

Current Visit: Yes Status: Acute Code(s): S02.2XXA - FRACTURE OF NASAL BONES, INIT ENCNTR FOR CLOSED FRACTURE SNOMED Code(s): 263171005

Comment:

-For F/U with plastic surgeon in outpt

(5) Rib fracture

Current Visit: Yes Status: Acute Code(s): S22.39XA - FRACTURE OF ONE RIB, UNSP SIDE, INIT FOR CLOS FX SNOMED Code(s): 33737001

Comment:

#Minimally displaced 9th rib fx, left:

-Will encourage to use incentive spirometry

-Given pt has shallow breathing due to pain, will place pt on incentive spirometry, however, her psychosis creates barrier to her compliance

(6) DVT prophylaxis Current Visit: Yes Status: Acute Code(s): IMO0001 - SNOMED Code(s): 305058001 Comment:

-Continue SCD -Pt ambulates

Status and Disposition:

-For transfer to BSU when BSU has bed

<Electronically signed by Frederick R Caballes MD> 09/21/18 1244

Entered by: Frederick R Caballes MD Entered Date/Time: 09/21/18 1237

Copy to:

CC: Frederick R Caballes MD